

# Toenail resection

*Minor surgery video series*

Charles Czarnowski MD CCFP

David Ponka MD CM CCFP(EM)

Ravi Rughani MD CCFP

Paul Geoffrion MD CCFP

This month, check out the final minor surgery video—"Onychocryptosis: Wedge Resection"—from the Élisabeth Bruyère Family Medicine Centre in Ottawa, Ont. The video reviews the equipment, technique, and postoperative care required for this procedure. In this month's Praxis article (page 1561), the Vandenbos procedure—an alternative treatment for onychocryptosis—is described.

The video "Onychocryptosis: Wedge Resection" is available at [www.cfp.ca](http://www.cfp.ca). Go to this article on-line, then click on **CFPlus** in the menu at the top right-hand side of the page.

Past minor surgery procedure videos can be accessed on-line at [www.cfp.ca](http://www.cfp.ca). On the homepage, click on **Collections** in the left-hand menu, then click on **Video Series**.

## Video 6. Onychocryptosis: wedge resection



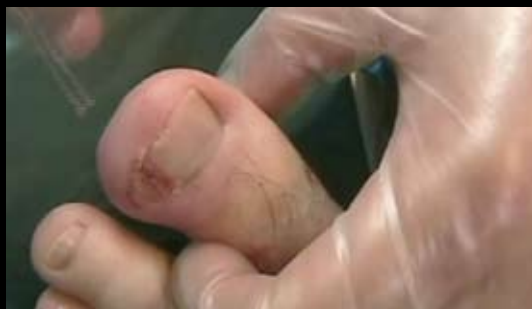

### Competing interests

None declared

Drs Czarnowski and Ponka are Assistant Professors in the Department of Family Medicine at the University of Ottawa in Ontario. Dr Rughani is a family practitioner at the Geraldton District Hospital in Geraldton, Ont. Dr Geoffrion is a family practitioner in Calgary, Alta.



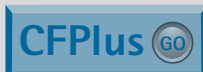

The video "Onychocryptosis: Wedge Resection" is available at [www.cfp.ca](http://www.cfp.ca). Go to the full text of this article on-line, then click on **CFPlus** in the menu at the top right-hand side of the page.