

12. Hillner BE, Ingle JN, Chlebowski R, Gralow J, Yee JC, Janjan NA, et al. American Society of Clinical Oncology 2003 update on the role of bisphosphonates and bone health issues in women with breast cancer. *J Clin Oncol* 2003;21(21):4042-57.
13. Kyle RA, Yee GC, Somerfield MR, Flynn PJ, Halabi S, Jagannath S, et al. American Society of Clinical Oncology 2007 clinical practice guideline update on the role of bisphosphonates in multiple myeloma. *J Clin Oncol* 2007;25(17):2464-72.
14. Saad F, Gleason DM, Murray R, Tchekmedyian S, Venner P, Lacombe L, et al. A randomized, placebo-controlled trial of zoledronic acid in patients with hormone-refractory metastatic prostate carcinoma. *J Natl Cancer Inst* 2002;94(19):1458-68.
15. Khosla S, Burr D, Cauley J, Dempster DW, Ebeling PR, Felsenberg D, et al. Bisphosphonate-associated osteonecrosis of the jaw: report of a task force of the American Society for Bone and Mineral Research. *J Bone Miner Res* 2007;22(10):1479-91.
16. Peters E, Lovas GL, Wysocki GP. Lingual mandibular sequestration and ulceration. *Oral Surg Oral Med Oral Pathol* 1993;75(6):739-43.
17. Bamias A, Kastritis E, Bamia C, Mouloupoulos LA, Melakopoulos I, Bozas G, et al. Osteonecrosis of the jaw in cancer after treatment with bisphosphonates: incidence and risk factors. *J Clin Oncol* 2005;23(34):8580-7.
18. Marx RE, Sawatari Y, Fortin M, Broumand V. Bisphosphonate-induced exposed bone (osteonecrosis/osteopetrosis) of the jaws: risk factors, recognition, prevention, and treatment. *J Oral Maxillofac Surg* 2005;63(11):1567-75.
19. Mavrokokki T, Cheng A, Stein B, Goss A. Nature and frequency of bisphosphonate-associated osteonecrosis of the jaws in Australia. *J Oral Maxillofac Surg* 2007;65(3):415-23.
20. Dimitrakopoulos I, Magopoulos C, Karakasis D. Bisphosphonate-induced avascular osteonecrosis of the jaws: a clinical report of 11 cases. *Int J Oral Maxillofac Surg* 2006;35(7):588-93.
21. Cafo AM, Barbarano LA, Andriani A. Osteonecrosis of the jaw associated with chronic bisphosphonates therapy: an Italian experience [abstract]. *Blood* 2005;106(11):5152a.
22. Dimopoulos MA, Kastritis E, Anagnostopoulos A, Melakopoulos I, Gika D, Mouloupoulos LA, et al. Osteonecrosis of the jaw in patients with multiple myeloma treated with bisphosphonates: evidence of increased risk after treatment with zoledronic acid. *Haematologica* 2006;91(7):968-71.
23. Durie BG, Katz M, Crowley J. Osteonecrosis of the jaws and bisphosphonates. *N Engl J Med* 2005;353(1):99-102.
24. Tosi P, Zamagni E, Cangini D, Tacchetti P, Offidani M, Ronconi S, et al. Bisphosphonates and osteonecrosis of the jaws: incidence in a homogeneous series of patients with newly diagnosed multiple myeloma treated with zoledronic acid [abstract]. *Blood* 2005;106(11):3461a.
25. Felsenberg D, Hoffmeister B, Amiling M. Bisphosphonattherapie assoziierte. *Kiefernekrosen Deutsches Arzteblatt*. In press.
26. Lam DK, Sándor GK, Holmes HI, Evans AW, Clokie CM. A review of bisphosphonate-associated osteonecrosis of the jaws and its management. *J Can Dent Assoc* 2007;73(5):417-22.
27. Kyle RA, Yee GC, Somerfield MR, Flynn PJ, Halabi S, Jagannath S, et al. American Society of Clinical Oncology 2007 clinical practice guideline update on the role of bisphosphonates in multiple myeloma. *J Clin Oncol* 2007;25(17):2464-72.
28. Zavras AI, Zhu S. Bisphosphonates are associated with increased risk for jaw surgery in medical claims data: is it osteonecrosis? *J Oral Maxillofac Surg* 2006;64(6):917-23.
29. Melo M, Obeid G. Osteonecrosis of the jaws in patients with a history of receiving bisphosphonate therapy. Strategies for prevention and early recognition. *J Am Dent Assoc* 2005;136(12):1675-81.
30. Ruggiero S, Gralow J, Marx RE, Hoff AO, Schubert MM, Huryn JM, et al. Practical guidelines for the prevention, diagnosis, and treatment of osteonecrosis of the jaw in patients with cancer. *J Oncol Pract* 2006;2(1):7-14.
31. Farah CS, Savage NW. Oral ulceration with bone sequestration. *Aust Dent J* 2003;48(1):61-4.



Punch biopsy

Minor surgery video series

Charles Czarnowski MD CCFP

David Ponka MD CM CCFP(EM)

Ravi Rughani MD CCFP

Paul Geoffrion MD CCFP

This month, check out the latest minor surgery video—"Punch Biopsy"—from the Élisabeth Bruyère Family Medicine Centre in Ottawa, Ont. The video reviews the equipment, technique, and postoperative care required for this procedure.

The video "Punch Biopsy" is available at www.cfp.ca. Go to this article on-line, then click on **CFPlus** in the menu at the top right-hand side of the page.

Video 2. Punch biopsy



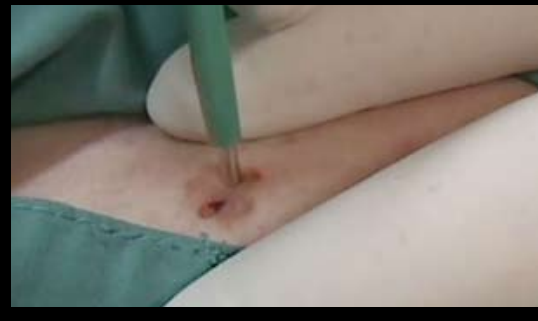

Past minor surgery procedure videos can be accessed on-line at www.cfp.ca. On the homepage, click on **Collections** in the left-hand menu, then click on **Video Series**.

Competing interests

None declared

Drs Czarnowski and Ponka are Assistant Professors in the Department of Family Medicine at the University of Ottawa in Ontario. **Dr Rughani** is a family practitioner at the Geraldton District Hospital in Geraldton, Ont. **Dr Geoffrion** is a family practitioner in Calgary, Alta.



The video "Punch Biopsy" is available at www.cfp.ca. Go to the full text of this article on-line, then click on **CFPlus** in the menu at the top right-hand side of the page.