

Competing interests

None declared

Correspondence

Dr Chien-Ping Chiang, Department of Dermatology, Tri-Service General Hospital, National Defense Medical Center, No. 325, Sec. 2, Chenggong Rd, Neihu District, Taipei City 114, Taiwan (R.O.C.); e-mail c.p.chiang@gmail.com

References

1. Kliegman RM, Behrman RE, Jenson HB, Stanton BF, editors. *Nelson textbook of pediatrics*. 18th ed. Philadelphia, PA: Saunders Elsevier; 2007.
2. Treadwell PA. Eczema and infection. *Pediatr Infect Dis J* 2008;27(6):551-2.
3. Eichenfield LF, Hanifin J, Luger T, Stevens S, Pride H. Consensus conference on pediatric atopic dermatitis. *J Am Acad Dermatol* 2003;49(6):1088-95.
4. Wollenberg A, Wetzel S, Burgdorf WH, Haas J. Viral infections in atopic dermatitis: pathogenic aspects and clinical management. *J Allergy Clin Immunol* 2003;112(4):667-74.
5. Jen M, Chang MW. Eczema herpeticum and eczema vaccinatum in children. *Pediatr Ann* 2010;39(10):658-64. DOI:10.3928/00904481-20100922-05.
6. Rakel RE, Bope ET, editors. *Conn's current therapy*. Philadelphia, PA: Saunders Elsevier; 2011.
7. Studdiford JS, Valko GP, Belin LJ, Stonehouse AR. Eczema herpeticum: making the diagnosis in the emergency department. *J Emerg Med* 2011;40(2):167-9.
8. Cole C, Gazewood J. Diagnosis and treatment of impetigo. *Am Fam Physician* 2007;75(6):859-64.
9. Wolff K, Johnson RA, Suurmond D. *Fitzpatrick's color atlas and synopsis of clinical dermatology*. 6th ed. New York, NY: McGraw-Hill; 2009.
10. Habif TP, editor. *Clinical dermatology. A color guide to diagnosis and therapy*. 5th ed. Philadelphia, PA: Mosby Elsevier; 2009.
11. Feye F, Halleux CD, Gillet J, Vanpee D. Exacerbation of atopic dermatitis in the emergency department. *Eur J Emerg Med* 2004;11(6):360-2.

— * * * —



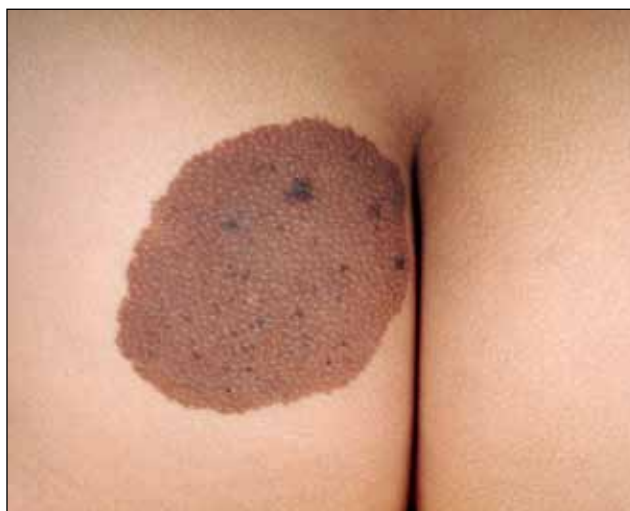

Can you identify this condition?

Marisa G. Ponzo MD PhD Eiman Nasser MD

A 3-year-old girl presents with a 5-cm by 7-cm hyperpigmented patch containing 3 dark, circular, well-defined papules on her left buttocks. Her parents claim that the lesion was present at birth, but that it has grown in size and changed in pattern and colour over the past 2 years. She is otherwise healthy and not taking any medications.

The most likely diagnosis is

1. Nevomelanocytic nevus
2. Lentigo
3. Café au lait spot
4. Malignant melanoma
5. Speckled lentiginous nevus

Answer on page 1364