

## Dermacase



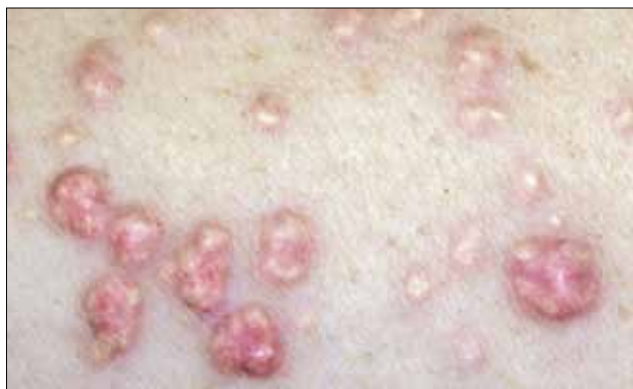

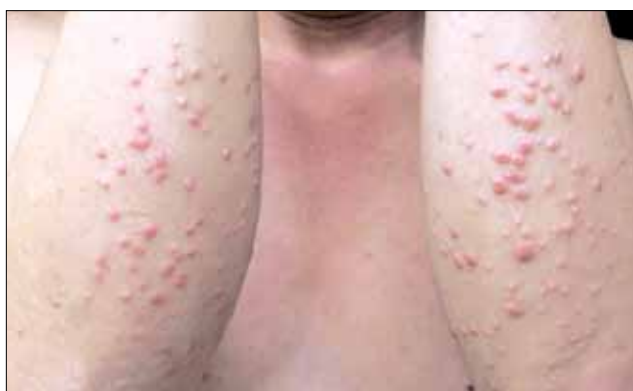

### Can you identify this condition?

Yu-Wen Yeh MD Yu-Fei Chen MD Bai-Yao Wu MD

A 40-year-old man presented with a 3-month history of progressive skin eruption on the extensor surface of his extremities, including the forearms, elbows, and knees. The lesions were discrete, asymptomatic, yellowish papules to nodules. A biochemical profile revealed hyperglycemia and hypertriglyceridemia.

#### The most likely diagnosis is

1. Sarcoidosis
2. Langerhans cell histiocytosis
3. Eruptive xanthomas
4. Molluscum contagiosum
5. Acute generalized exanthematous pustulosis

Answer on page 538

## Ophthapproblem



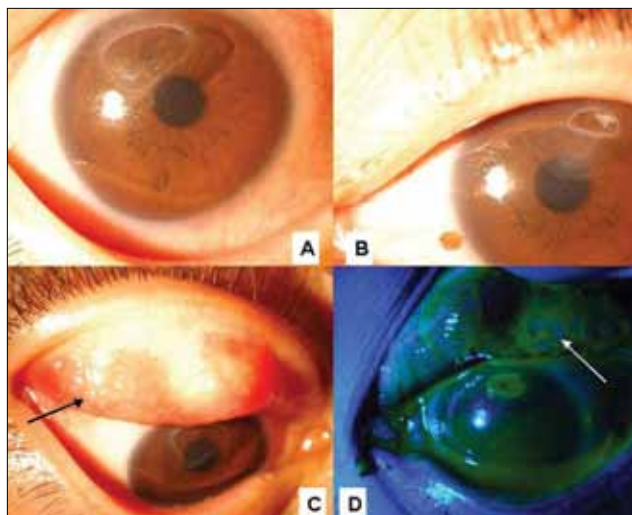

### Can you identify this condition?

Kunyong Xu MPH Vishal Jhanji MD

An 11-year-old boy presented with a chronic history of itching and watering eyes, photophobia, and marked redness in both eyes. On examination, visual acuity was 20/20 for both eyes. Slit lamp examination revealed a shield ulcer with a clear base on the right cornea (**Figure 1A**). The left cornea had a shield ulcer with a similar clinical picture (**Figure 1B**). Right eyelid eversion revealed papillae under the lid (arrow, **Figure 1C**). Lid eversion of the left eye showed papillae after staining with 1% sodium fluorescein dye (arrow, **Figure 1D**). There was no evidence of corneal infiltration and the anterior chamber was quiet in both eyes. The intraocular pressure was 14 mm Hg in each eye. There was no history of systemic allergy, allergic bronchitis, or skin allergy.

#### The most likely diagnosis is

1. Vernal keratoconjunctivitis with shield ulcers
2. Atopic keratoconjunctivitis
3. Fibrosing conjunctivitis

Answer on page 540